

ISSN 1674-4500

CN 44-1630/R

Journal of Molecular Imaging

分子影像学杂志

2022
Volume 45
Number 3



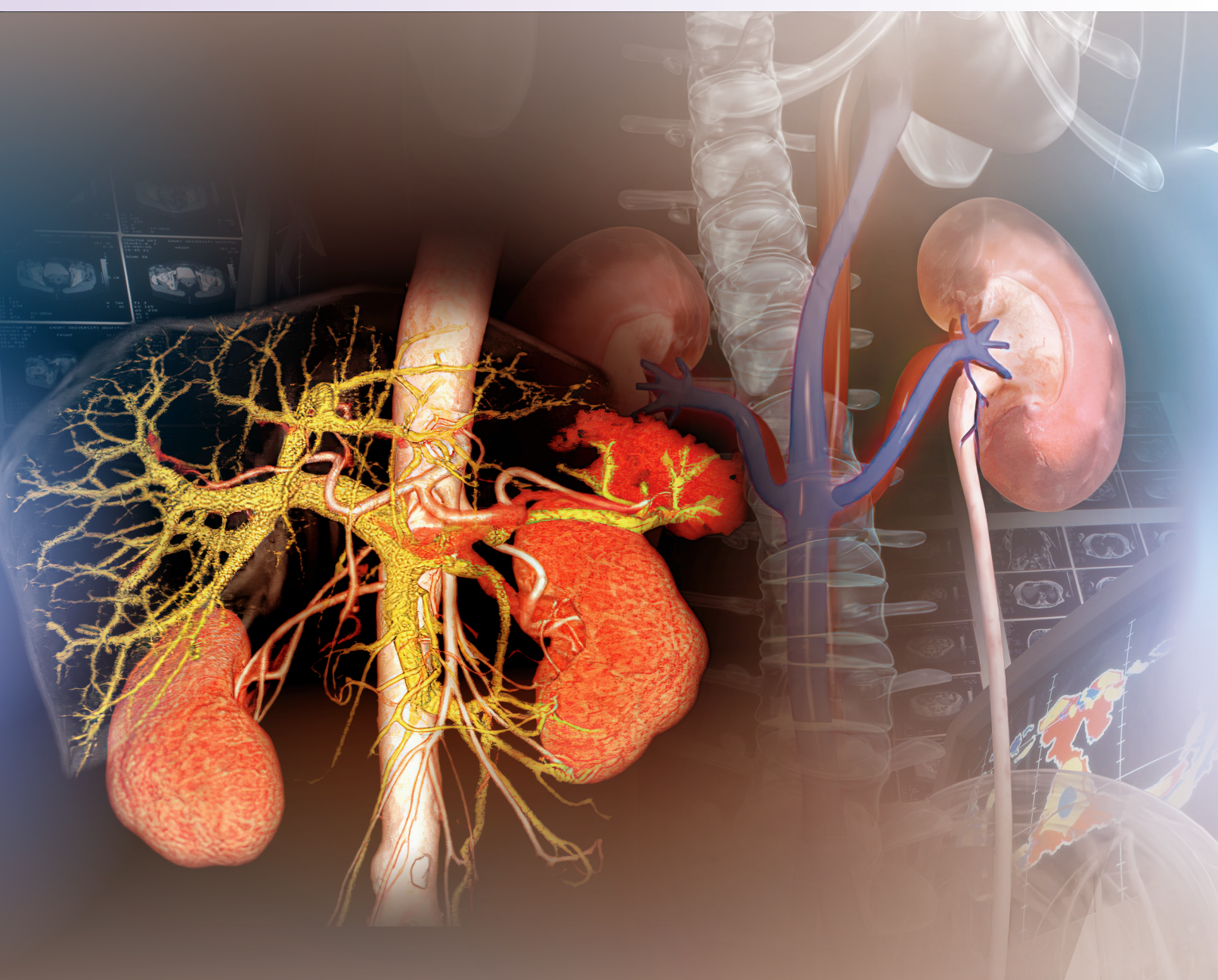

- 中国科技核心期刊(中国科技论文统计源期刊)
- 中国学术期刊综合评价数据库(CAJCED)统计源期刊
- 《中国核心期刊(遴选)数据库》收录期刊
- 美国《乌利希期刊指南》(Ulrichsweb)来源期刊

分子影像学杂志

第 45 卷 第 3 期 2022 年 5 月

目 次

临床研究

- 313 T2*加权血管成像联合三维动脉自旋标记在单侧颈内动脉慢性闭塞后脑灌注状态评估中的应用
周建国,符大勇,卢明聪,孟云,胡方云
- 317 胎盘植入MRI征象:出现两种或以上异常MRI征象时诊断准确性更高
陈斐,张盼盼,王立晶
- 323 唾液腺超声评分联合核素显像对干燥综合征具有较高的诊断价值
张楠,刘辉,乔薇,朱成涛,王丽杰,张惠敏,叶新华,吴卫华
- 330 表观扩散系数值评估直肠癌分化程度及瘤体微观结构的价值
李香莹,刘丽杰,梁其洲,赵国栋,王世旺,袁园,符水喜,何冬雷,李强
- 335 3.0 T MRI联合血清DR-70检测显著提高早期结直肠癌的诊断效能
李粤,侯佳宁,吕国庆
- 339 基于CT影像组学对T1期肺腺癌淋巴结转移有较高的预测价值
欧阳振,于利智,张妹,孔令梅
- 344 内镜下钳夹活检诊断胃息肉病变性质及与病理诊断的差异
杨宏,周敏,王治东,任宏飞,张铭光
- 348 高分辨率磁共振评估颈动脉粥样硬化斑块与脑梗死患者血浆Lp-PLA2水平相关性
吴经纬,吴水仙,陈斌
- 353 重症胰腺炎患者螺旋CT灌注参数与炎症指标及临床症状的关系
唐山宝,安春霞,则学英
- 358 阴式超声测量双侧搏动指数结合血清雌孕激素水平检测在异位妊娠患者诊断中的作用
陈雨骤,周俊宇
- 363 胰腺CT可评估腹腔镜胰十二指肠切除术治疗胰头恶性肿瘤的效果
刘平,彭盛坤
- 369 双能量CT肺灌注在肺栓塞诊断及危险分层中的价值
冯庆,李涛,李筱漾,梁洪峰,陈赛琼,彭鹏
- 374 超声诊断甲状腺癌的敏感度和特异性高于MSCT
魏红梅,罗雪,罗艺,张玉霖,明媛
- 378 MSCT联合血清MP-IgM、MP-Ab检测对小儿支原体感染肺炎有较高的诊断价值
李小容,唐川婷,高广川,侯小艳
- 382 颈动脉彩超检查指标与脑白质病变及认知功能改变的相关性
任孝林,周晓梅,杨茹,周芯羽
- 387 MRI纹理特征评估乳腺癌脉管浸润及其对病理信息缺失的填充
姜剑榕,陈宋全,李毓安,黄清存,曾凤仙
- 394 CT血管造影联合血清同型半胱氨酸、脂蛋白(a)及B型脑钠肽在评估冠状动脉硬化狭窄中的临床价值
黄烈,刁明锐,吕志民,王炎林,邓诗武,刘磊,陈宏,杨春红
- 400 超声引导下甲状腺细针穿刺对甲状腺乳头状癌的诊断价值
丁文君,林逢春,陶亚奎,孙建伟,张瑜
- 404 超声对导管型乳腺癌与导管内乳头状瘤患者的诊断价值
崔红,刘沅林,陈亮

- 408 经会阴彩色多普勒超声可评估盆底生物电反馈刺激治疗产后女性压力性尿失禁的效果
朱璇璇,魏宁,朱晨
- 413 经颅多普勒超声在体外膜肺氧合患者脑血流动力学监测及预后评估中的应用
李乐,王曼,刘振霖
- 419 基于MSCT回归模型术前诊断结肠癌患者癌旁肿瘤沉积的价值
杨桂才,朱福成
- 424 孕中晚期超声胎膜厚度联合血清IL-6、C反应蛋白预测早产发生的临床价值
刘德永,汪劲松,郑智超,何嘉辉,姚公志
- 429 三维散斑跟踪超声心动图评估高血压右束支传导阻滞对右心室大小及功能的影响
白丽娟,赵国强,赵恩晨,王亮邦,杨采琴
- 433 基于呼吸双相CT定量参数早期诊断慢性阻塞性肺疾病
李吉超,秦舒婕,陈林,王雁
- 437 三期动态CT增强扫描联合超声支气管镜对周围型肺癌患者的诊断效能
郭清,陈天全,黄猛,黎国喜
- 442 血清烟曲霉IgG、G试验及半乳甘露聚糖对慢性肺曲霉病的诊断价值
李天义,汤春梅,潘育文,肖海浩,苏雯婕

综述

- 447 定量磁共振T2映射成像在椎间盘退变中的研究进展
薛丛洋,王楠,徐文强,席志鹏,谢林
- 454 分子靶向探针在血栓诊断中的应用
汪楷淳,刘楚轩,郑元元
- 459 基于深度学习的多模态医学影像研究进展
王宗敏,福林,高云玥

总编辑:陈望忠

本期责任编辑:林萍,郎朗

本期责任校对:孙昌朋,林立华,张庭玉

期刊基本参数:CN 44-1630/R*1977*b*A4*160*zh+en*P* ¥ 22:00*1000*30*2022-03

出版日期:2022-05-20

FENZI YINGXIANGXUE ZAZHI

Journal of Molecular Imaging

Volume 45 Number 3 May 2022

Contents

Clinical Research

- 313 Application of T2* weighted angiography and 3D ASL in evaluation of cerebral perfusion after unilateral internal carotid artery chronic occlusion
ZHOU Jianguo, FU Dayong, LU Mingcong, MENG Yun, HU Fangyun
- 317 MRI signs of placenta accreta: the presence of at least two abnormal MRI signs has a high diagnostic value
CHEN Fei, ZHANG Panpan, WANG Lijing
- 323 Diagnostic value of salivary gland ultrasound score combined with radionuclide imaging in Sjogren's syndrome
ZHANG Nan, LIU Hui, QIAO Wei, ZHU Chengtao, WANG Lijie, ZHANG Huimin, YE Xinhua, WU Weihua
- 330 Value of MRI diffusion weighted imaging parameter ADC value in evaluating the differentiation degree and tumor microstructure of rectal cancer
LI Xiangying, LIU Lijie, LIANG Qizhou, ZHAO Guodong, WANG Shiwang, YUAN Yuan, FU Shuixi, HE Donglei, LI Qiang
- 335 Application of 3.0 T MRI combined with serum DR-70 detection in early diagnosis of colorectal cancer
LI Yue, HOU Jianing, LÜ Guoqing
- 339 Prediction value of CT-based radiomics in lymph node metastasis of T1 lung adenocarcinoma
OUYANG Zhen, YU Lizhi, ZHANG Mei, KONG Lingmei
- 344 Difference between endoscopic clamp biopsy and pathological diagnosis of gastric polyp
YANG Hong, ZHOU Min, WANG Zhidong, REN Hongfei, ZHANG Mingguang
- 348 Relationship between carotid atherosclerotic plaque and plasma Lp-PLA2 level in patients with cerebral infarction based on high-resolution magnetic resonance scanning
WU Jingwei, WU Shuixian, CHEN Bin
- 353 Relationship between spiral CT perfusion parameters and C-reactive protein, procalcitonin, serum amylase, hematocrit and clinical symptoms in patients with severe pancreatitis
TANG Shanbao, AN Chunxia, ZE Xueying
- 358 Efficacy of vaginal ultrasound measurement of bilateral pulsatility index in combination with serum estrogen and progesterone testing in the diagnosis of ectopic pregnancy
CHEN Yuzhou, ZHOU Junyu
- 363 Effect of laparoscopic pancreaticoduodenectomy for pancreatic head malignant tumor and imaging analysis of pancreas before and after operation
LIU Ping, PENG Shengkun
- 369 Diagnosis and risk stratification of pulmonary embolism by dual-energy CT perfusion
FENG Qing, LI Tao, LI Xiaoyang, LIANG Hongfeng, CHEN Saiqiong, PENG Peng
- 374 Characteristics and diagnostic value of ultrasound and MSCT for thyroid cancer
WEI Hongmei, LUO Xue, LUO Yi, ZHANG Yulin, MING Yuan
- 378 Diagnostic efficacy of multi-slice spiral CT combined with serum MP-IgM and MP-Ab detection in children with mycoplasma pneumonia
LI Xiaorong, TANG Chuanting, GAO Guangchuan, HOU Xiaoyan
- 382 Correlation of carotid artery color Doppler ultrasound examination indexes, white matter lesions and cognitive function changes
REN Xiaolin, ZHOU Xiaomei, YANG Ru, ZHOU Xinyu
- 387 MRI texture feature on breast cancer vascular invasion assessment and missing histological information imputation
JIANG Jianrong, CHEN Songquan, LI Yu'an, HUANG Qingcun, ZENG Fengxian
- 394 Clinical value of CT angiography combined with serum homocysteine, lipoprotein (a) and B-type natriuretic peptide in evaluating coronary atherosclerosis stenosis
HUANG Lie, DIAO Mingrui, LÜ Zhimin, WANG Yanlin, DENG Shiwu, LIU Lei, CHEN Hong, YANG Chunhong

- 400 Diagnostic value of ultrasound-guided fine needle aspiration for papillary thyroid carcinoma
DING Wenjun, LIN Fengchun, TAO Yakui, SUN Jianwei, ZHANG Yu
- 404 Differential diagnosis of ductal breast cancer and intraductal papilloma by ultrasonography
CUI Hong, LIU Yuanlin, CHEN Liang
- 408 Transperineal color Doppler ultrasound parameters of women with postpartum stress urinary incontinence and effect of pelvic floor biofeedback electrical stimulation
ZHU Xuanxuan, WEI Ning, ZHU Chen
- 413 Application of transcranial Doppler ultrasound in cerebral hemodynamic monitoring and prognosis evaluation in patients with extracorporeal membrane pulmonary oxygenation
LI Le, WANG Man, LIU Zhenlin
- 419 Value of multi-slice spiral CT-based regression model in preoperative diagnosis of pericolic tumor deposits in patients with colorectal cancer
YANG Guicai, ZHU Fucheng
- 424 Clinical value of ultrasonic fetal membrane thickness combined with serum IL-6 and CRP in predicting premature delivery in the second and third trimesters of pregnancy
LIU Deyong, WANG Jinsong, ZHENG Zhichao, HE Jiahui, YAO Gongzhi
- 429 Effect of complete right bundle branch block on right ventricular volume and function assessed by three-dimensional speckle-tracking echocardiography
BAI Lijuan, ZHAO Guoqiang, ZHAO Enchen, WANG Liangbang, YANG Caiqin
- 433 Early diagnosis of chronic obstructive pulmonary disease based on quantitative parameters of inspiratory and expiratory dual-phase CT
LI Jichao, QIN Shujie, CHEN Lin, WANG Yan
- 437 Diagnostic efficacy of three-phase dynamic CT enhanced scanning combined with ultrasonic bronchoscopy in patients with peripheral lung cancer
GUO Qing, CHEN Tianquan, HUANG Meng, LI Guoxi
- 442 Diagnostic value of serum *Aspergillus fumigatus* IgG, serum G test and serum galactomannan in chronic pulmonary aspergillosis
LI Tianyi, TANG Chunmei, PAN Yuwen, XIAO Haihao, SU Wenjie

Review

- 447 Progress of quantitative magnetic resonance T2 mapping imaging in disc degeneration
XUE Congyang, WANG Nan, XU Wenqiang, XI Zhipeng, XIE Lin
- 454 Application of molecular targeting probe in thrombosis diagnosis
WANG Kaichun, LIU Chuxuan, ZHENG Yuanyuan
- 459 Research progress of multimodal medical imaging based on deep learning
WANG Zongmin, FU Lin, GAO Yunyue

Editorial Director: CHEN Wangzhong

Executive Editor: LIN Ping, LANG Lang

Executive Proofreaders: SUN Changpeng, LIN Lihua, ZHANG Tingyu

Publication Date: 2022-05-20