

中国科技核心期刊(中国科技论文统计源期刊) 《中国学术期刊综合评价数据库》(CAJCED)来源期刊
《中国核心期刊(遴选)数据库》收录期刊 《中文生物医学期刊文献数据库》收录期刊
《中国生物医学文献数据库》(CBM)收录期刊 JST 日本科学技术振兴机构数据库(日)

ISSN 1672-5131

CN44-1592/R

中国CT和MRI杂志[®]

ZHONGGUO CT HE MRI ZAZHI

CHINESE JOURNAL OF CT AND MRI



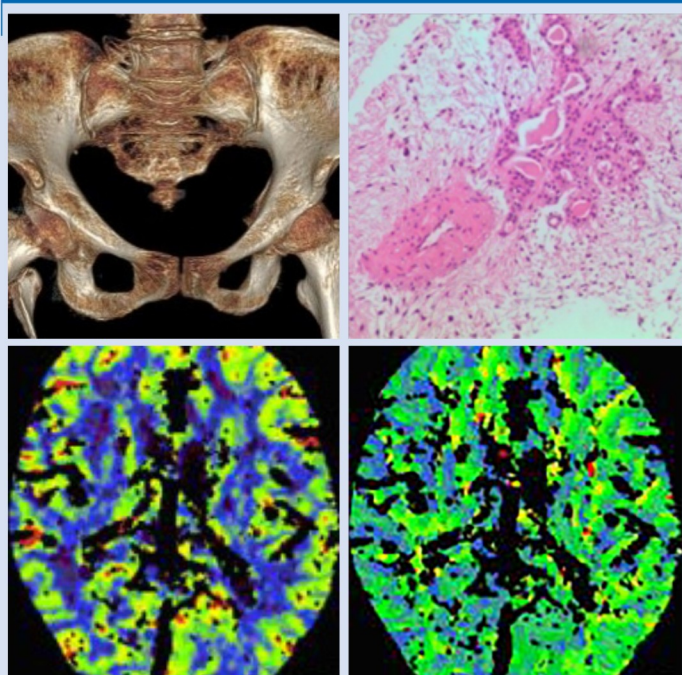

- 1 CT影像与纹理特征联合模型在甲状腺良恶性……
- 13 中枢神经系统血管外皮细胞瘤与脑膜瘤CT、MRI……
- 23 颅脑血管外皮细胞瘤MRI影像学表现及与病理……
- 35 急性颅脑损伤患者CT表现及诊断价值研究
- 65 肺癌患者MSCT影像学征象与血清肿瘤因子相关……
- 83 多层螺旋CT重建在早期肺癌检查中的应用
- 101 重型新型冠状病毒肺炎的CT半定量评分与氧合……
- 123 3.0T MRI动态增强扫描联合MB-DWI在乳腺癌……
- 145 CT灌注成像对宫颈癌临床分期、淋巴结转移的……
- 172 多层螺旋CT三维重建对股骨转子间骨折分型……
- 186 鼻腔多形性腺瘤一例



万方数据

ISSN 1672-5131



9 771672 513228



CHINESE JOURNAL OF CT AND MRI
MAY · 2022 VOL.20 第五期
总第一百五十一期

主 管

中华人民共和国教育部

主 办

北京大学深圳临床医学院
518036, 深圳市福田区莲花路1120号
北京大学第一医院

协 办

深圳市医信文化投资有限公司
深圳会慧门诊部

编 辑

中国CT和MRI杂志编辑委员会
518026, 深圳市福田区金田路4018号安联大厦B区5楼

名誉总编辑

韩金祥 滕皋军

总编辑

王成林

执行总编辑

王俊卿

副总编辑

卢光明 王振常 程敬亮 贾文霄
余永强 王毅翔 陈 芸 陈自谦
刘 刚

社 长

王成林

出 版

中国CT和MRI杂志社
518026, 深圳市福田区金田路4018号安联大厦B区5楼
电话: (0755) 83695203; 13510331556
传真: (0755) 83695203
E-mail: ctmri@vip.163.com

广告代理

深圳市医信文化投资有限公司
518026, 深圳市福田区金田路4018号安联大厦B区5楼
电话: (0755) 83695203; 13510331556
传真: (0755) 83695203

广告经营许可证

440300200009

印 刷

深圳市冠杰包装印刷有限公司

发 行

国内:深圳报刊发行局
国外:中国国际图书贸易总公司
(北京399信箱, 100044) 代号C8175

发行范围

国内外发行

订 购

全国各地邮电局
邮发代号:46-276

邮 购

中国CT和MRI杂志社出版发行部
518026, 深圳市福田区金田路4018号安联大厦B区5楼
电话: (0755) 83695203
传真: (0755) 83695203
E-mail: ctmri@vip.163.com

定 价

每期20元, 全年240元

国内统一连续出版物号

ISSN 1672-5131
CN 44-1592/R

版权归中国CT和MRI杂志社所有

除非特别声明, 本刊刊出的所有文章不代表
中国CT和MRI杂志社和本刊编委会的观点
本刊如有印装质量问题, 请向中国CT和MRI
杂志社出版发行部调换

目 次

论著·头颈部

CT影像与纹理特征联合模型在甲状腺良恶性结节鉴别中的

价值* 彭铮堃, 彭 云, 吴娜珊, 等 (1)

甲状腺腺瘤与乳头状癌的CT、MRI研究 张雪瑞, 白汉林, 刘士梅 (4)

锥形束CT在鼻咽癌调强放疗中摆位误差情况及对靶区、邻近

器官剂量的影响分析 冯凯华, 玉贵永, 邹良群 (7)

应用锥形束CT在埋伏牙定位及临床治疗中指导价值* 辜赵娜, 刘应凯. 代天国 (10)

中枢神经系统血管外皮细胞瘤与脑膜瘤CT、MRI鉴别诊断

价值研究* 张 涛, 彭 华, 杨彬彬, 等 (13)

MRI影像组学在胶质瘤术前分级评估中的应用 张昌飞, 杜福川, 张昌凯 (16)

CT诊断鞍区垂体腺瘤的准确性及MRI补充诊断的意义* ... 靳利敏, 孙箫音, 李 爽, 等 (20)

颅脑血管外皮细胞瘤MRI影像学表现及与病理对照分析* 郑小建, 胡大满 (23)

多模态MRI评估急性缺血性脑梗死侧支循环的临床分析* 周 杰, 王开乐, 张 欣 (26)

应用3D-CTA技术术前评估脑动脉瘤的临床意义* 贤赵中, 魏剑波, 李冬华, 等 (30)

头颅CT影像学指标评估自发性脑出血患者血肿的临床价值 ... 胡子良, 林燕惠, 殷 浩 (33)

急性颅脑损伤患者CT表现及诊断价值研究 杨 松, 卿仁强, 唐亚琴, 等 (35)

首发精神分裂症患者颅脑MRI影像学及与症状的关系* 陈 昱, 赵果城, 余 殊 (38)

颅脑超声、MSCT检查在新生儿颅内出血中的临床应用价值

分析 王成昊, 潘银梅, 文春霞, 等 (41)

CTA与DSA在颅内动脉瘤诊断中的对比研究 朱君孺, 陈宏山 (43)

颅内外动脉狭窄患者术前脑CT灌注成像特点及其对支架成形

术后发生CHS的预测价值 曾 庆, 曾宪强, 李 义, 等 (46)

MSCT、SPECT对脑白质疏松症的诊断价值及其全脑保护治疗

前后血流动力学分析* 高建强, 王 娟 (49)

DWI联合SWI在脑梗死治疗后转归中的影像价值分析* 季荣文, 李 彬, 魏 巍, 等 (51)

论著·胸部

CTA成像在冠心病筛查中的应用价值及其疾病相关危险因素

Logistic回归分析* 陈 伟, 杨晓瑜, 马 丽 (54)

DCE-MRI联合CA125、CA153对肺部良恶性肿瘤/结节鉴别效能

及意义* 杨安妮, 黎泳娥, 洪荣臻 (57)

基于CT影像组学评估射频消融术治疗晚期肺腺癌疗效 刘 涵, 方 桦, 魏雅萍 (61)

肺癌患者MSCT影像学征象与血清肿瘤因子相关性及其诊断

价值分析 周 红, 高亚洲 (65)

MSCT薄壁囊腔型肺癌、薄壁空洞性肺结核影像学特征及

鉴别诊断* 卫旭瑛, 白峥嵘, 孔令福, 等 (68)

MSCT在周围型肺癌术前诊断、鉴别诊断中的应用价值与

影像特点分析 郑添秀, 陈秋雁, 余 波, 等 (71)

肺腺癌MSCT影像学表现与CEA、CA125、CYFRA21-1的相关性

研究* 余敏林, 杨海霞, 孔杰俊, 等 (74)

高分辨胸部CT对肺炎型肺癌的鉴别诊断价值研究 杨晓静 (77)

基于¹⁸F-FDG PET/CT显像在非小细胞癌临床诊治中的价值

研究* 杨 兴, 王洪州, 黄 东, 等 (80)

校对编辑 张丽娜 张博涵 田 燕 高倩玉 排版编辑 陈婷娜 吴嘉敏 刘雅嘉

多层螺旋CT重建在早期肺癌检查中的应用	陆志前, 王成林, 龙飞翔, 等 (83)
CT肺动脉成像预测不同类型急性肺栓塞的右心功能情况及早期病死率	张 艳, 鄢 山, 何 浩, 等 (86)
65例小儿支原体肺炎胸部MSCT影像征象分析*	陈 超 (89)
亚厘米磨玻璃结节CT特点与临床病理的关系	陈 跃, 杜 坤, 沈 蕾 (92)
124例结缔组织病相关性肺间质病变的临床特点和HRCT表现的回顾性分析	何 杰, 张秀萍, 周 维, 等 (96)
重型新型冠状病毒肺炎的CT半定量评分与氧合指数相关性研究*	林春明, 黄 华, 杨根东, 等 (101)
CT在新型冠状病毒肺炎诊断及临床分型中的价值	刘祥龙, 李 燕, 房凌宇, 等 (105)
影像科尘肺合并肺结核患者高分辨率CT特征及其鉴别诊断价值研究	杨 洁, 冀瑞烨, 张玉祥 (108)
不同CT表现的HIV阴性患者肺部隐球菌感染的临床特征*	廖庆华, 董云旭, 黄珊珊, 等 (110)
应用CT冠状动脉钙化检测联合DCG检查对冠心病的临床诊断价值分析*	张 刚, 张川海 (113)
ECHO、DCG及MSCT冠脉成像在无临床症状心肌缺血临床诊断中的应用	魏 芳 (116)
动态心电图、超声及CTA对不同严重程度冠状动脉病变的诊断价值	马红丽, 任玉菊, 许 磊, 等 (119)
3.0T MRI动态增强扫描联合MB-DWI在乳腺癌诊断中的临床价值研究	王智宝, 周志强, 王 哲, 等 (123)
单指数、双指数模型扩散加权成像在鉴别乳腺良恶性病变的应用研究*	田 野, 陈海东, 刘玉涛, 等 (126)
多参数MR影像组学标签鉴别非典型纤维腺瘤与浸润性乳腺癌*	杜小萌, 陈艾琪, 曹胜男, 等 (130)

论著·腹部

肝脏局灶性增生与炎症型腺瘤的MRI诊断和鉴别诊断*	卢志超, 陈水斌, 赖建钟 (134)
结直肠癌肝转移灶MSCT增强扫描影像学特征分析*	高连荣 (137)
EUS检查与MRCP成像对IPMN良恶性鉴别诊断效能对比	王淳正, 许来艳, 侯莉莉 (139)
MRI多b值DWI成像对慢性肾病患者分期的评估价值研究	郭永榜, 张晓亚, 郭青榜, 等 (142)
CT灌注成像对宫颈癌临床分期、淋巴结转移的评估价值分析	李金栾 (145)
胎儿脐带体发育不全经腹壁超声、磁共振影像学表现及其诊断价值分析*	吕洪兵, 梁 娜, 李 京, 等 (148)
CT、超声引导下进行腹腔神经节阻滞的应用价值探讨	汤 蓓, 张 玲, 张 骞, 等 (151)
23例原发性十二指肠腺癌多层螺旋CT图像表现及鉴别诊断研究*	李 丹 (154)
结直肠腺癌CT纹理分析征象与病理组织学的相关性研究*	张二宁, 朱鸢翔, 鲍志国, 等 (157)
CT征象鉴别肠道良恶性疾病的临床价值	高延忠, 王警建, 张军俭, 等 (160)
MSCT重建技术、直肠三维超声在肛瘘临床诊治中的价值	吴 洪, 闫晓春, 弋 坤 (163)

论著·骨骼肌肉

良性骨病变DR、CT侵袭征象表现及鉴别诊断*	周浩亮, 沈远望, 杨 慧, 等 (166)
多层螺旋CT对儿童长骨骨肉瘤影像学征象及诊断价值分析*	万 俊 (169)
多层螺旋CT三维重建对股骨转子间骨折分型诊断及手术方案指导价值*	谢 锋, 张明勇 (172)
基于MRI的伪CT图像对骶髂关节炎结构性病变的诊断效能	董晚亭, 潘小文, 罗容智, 等 (175)
中老年人群中不同胸腰椎骨密度的定量CT分析*	蒋新新, 钱伟军, 李 立 (179)
多层螺旋CT、磁共振检查对MPNST的诊断价值对比*	陈 君, 连 鹏, 蒋士杰, 等 (183)

短篇

鼻腔多形性腺瘤一例	娄 琴, 李邦国, 徐春艳, 等 (186)
颅底病变术后颈内动脉假性动脉瘤一例	张明星, 谢明国 (187)
《中国CT和MRI杂志》参考文献要求及注意事项	(129)
关于书写作者单位名称和作者信息的要求	(156)

“*”表示基金文章

自2020年10月起,本刊正式启用线上采编系统,作者在线投稿步骤如下:(1)登录网址www.diagnoschina.com,点击“投稿”; (2)填写注册信息,获取用户名及密码; (3)登录并查看投稿须知、论文模版及版权,根据指引进行投稿。

Responsible Institution

Ministry of Education, the People's Republic of China

SponsorPeking University Shenzhen Clinic Medical College
First Medical College of Peking University**Co-organizers**Shenzhen Yixin Culture Investment Co., Ltd.
Shenzhen Huihui Clinic**Editing**Editorial Department of Chinese Journal of CT and MRI
5th Floor, Area B, Allianz Building, 4018 Jintian Road,
Futian District, Shenzhen 518026**Honorary Chief Editor**

Han Jinxiang(韩金祥) Teng Gaojun(滕皋军)

Editor-in-chief

Wang Chenglin(王成林)

Executive Editor

Wang Junqing(王俊卿)

Deputy Editor-in-chiefLu Guangming(卢光明) Wang Zhenchang(王振常)
Cheng Jingliang(程敬亮) Jia Wenxiao(贾文霄)
Yu Yongqiang(余永强) Wang Yixiang(王毅翔)
Chen Yun(陈芸) Chen Ziqian(陈自谦)
Liu Gang(刘刚)**President**

Wang Chenglin(王成林)

PublishingEditorial Department of Chinese Journal of CT and MRI
5th Floor, Area B, Allianz Building, 4018 Jintian Road,
Futian District, Shenzhen 518026
Tel: (0755)83695203
Fax: (0755)83695203
E-mail: ctmri@vip.163.com**Printing**Guanjie Packaging Printing Co., Ltd, Shenzhen
Overseas Distributor
China International Book Trading Corporation
P.O.Box399, Beijing, China Code No.C8175**Mail-Order**Publishing & Circulation Section, Publishing House
Editorial Department of Chinese Journal of CT and MRI
5th Floor, Area B, Allianz Building, 4018 Jintian Road,
Futian District, Shenzhen 518026
Tel: (0755)83695203; 13510331556
Fax: (0755)83695203
E-mail: ctmri@vip.163.com**CSSN**ISSN 1672-5131
CN 44-1592/R**Copyright Notice**

All articles published represent the opinions of the authors, do not reflect the official policy of the editorial department of Chinese Journal of CT and MRI & the editorial board, unless this is clearly specified

Tips

Articles for magnetic resonance studies group of radiological society of China's professional journals

CONTENTS

HEAD AND NECK IMAGING

- The Value of Combination Model based on Texture Analysis Combined with CT Finds in Differentiating Benign and Malignant Thyroid Nodules*PENG Zheng-kun, PENG Yun, WU Na-shan, et al.(1)
- Study on CT and MRI of Thyroid Adenoma and Papillary Thyroid CarcinomaZHANG Xue-rui, BAI Han-lin, LIU Shi-mei.(4)
- Setup Errors of Cone Beam CT in Intensity Modulated Radiotherapy for Nasopharyngeal Carcinoma and Its Influences on Target Volume and Adjacent Organ DoseFENG Kai-hua, YU Gui-yong, ZOU Liang-qun.(7)
- Cone Beam CT in the Positioning and Clinical Treatment of Mandibular Embedded and Impacted Teeth*GU Zhao-na, LIU Ying-kai, DAI Tian-guo.(10)
- Value of CT and MRI in Differential Diagnosis of Hemangiopericytoma and Meningiomas in Central Nervous System*ZHANG Tao, PENG Hua, YANG Bin-bin, et al.(13)
- Application of MRI Radiomics in Assessing the Preoperative Grading of GliomaZHANG Chang-fei, DU Fu-chuan, ZHANG Chang-kai.(16)
- Accuracy of CT in the Diagnosis of Pituitary Adenoma in the Sellar Region and the Significance of MRI Supplementary Diagnosis*JIN Li-min, SUN Xiao-yin, LI Shuang, et al.(20)
- Comparison on MRI Imaging Manifestations and Pathology of Craniocerebral Hemangiopericytoma*ZHENG Xiao-jian, HU Da-man.(23)
- Clinical Analysis of Multimodal MRI in the Evaluation of Collateral Circulation in Acute Ischemic Stroke*ZHOU Jie, WANG Kai-le, ZHANG Xin.(26)
- Clinical Significance of 3D-CTA Technology in Evaluating Cerebral Aneurysm before Operation*XIAN Zhao-zhong, WEI Jian-bo, LI Dong-hua, et al.(30)
- Evaluation of Hematoma in Patients with Spontaneous Cerebral Hemorrhage by Head CT ImagingHU Zi-liang, LIN Yan-hui, YIN Hao.(33)
- CT Findings of Patients with Acute Craniocerebral Injury and Their Diagnostic ValueYANG Song, QING Ren-qiang, TANG Ya-qin, et al.(35)
- Relationship between Craniocerebral MRI Manifestations and Clinical Symptoms in Patients with First Episode Schizophrenia*CHEN Yu, ZHAO Guo-cheng, YU Shu.(38)
- Clinical Application Value of Craniocerebral Ultrasound and MSCT in Neonatal Intracranial HemorrhageWANG Cheng-hao, PAN Yin-mei, WEN Chun-xia, et al.(41)
- Comparative Study of CTA and DSA in the Diagnosis of Intracranial AneurysmsZHU Jun-ru, CHEN Hong-shan.(43)
- Features of Preoperative Brain CT Perfusion Imaging in Patients with Intracranial and Extracranial Artery Stenosis and Their Predictive Value on CHS after StentingZENG Qing, ZENG Xian-qiang, LI Yi, et al.(46)
- Analysis on MSCT and SPECT for Leukoaraiosis and the Changes of Hemodynamics before and after whole Brain Protective Treatment*GAO Jian-qiang, WANG Juan.(49)
- Imaging Value of DWI Combined with SWI in the Outcomes after Cerebral Infarction Treatment*JI Rong-wen, LI Bin, WEI Wei, et al.(51)

CHEST IMAGING

- Application of CT Angiography (CTA) in the Screening of Coronary Heart Disease and Logistic Regression Analysis of Related Risk Factors Affecting the Disease*CHEN Wei, YANG Xiao-yu, MA Li.(54)
- The Efficacy and Significance of DCEMRI Combined with CA125 and CA153 in Distinguishing Benign and Malignant Masses/Nodules in the Lungs*YANG An-ni, LI Yong-e, HONG Rong-zhen.(57)
- Study on the Evaluation of the Efficacy of Radiofrequency Ablation in the Treatment of Advanced lung Adenocarcinoma based on CT ImagingLIU Han, FANG Hua, WEI Ya-ping.(61)
- Correlation between MSCT Imaging Signs and Serum Tumor Factors in Patients with Lung Cancer and Its Diagnostic ValueZHOU Hong, GAO Ya-zhou.(65)
- MSCT Imaging Features and Differential Diagnosis of Lung Cancer with Thin-Walled Cavity and Thin-Walled Cavitory Tuberculosis*WEI Xu-ying, BAI Zheng-rong, KONG Ling-fu, et al.(68)
- Application Value and Imaging Features of MSCT in Preoperative Diagnosis and Differential Diagnosis of Peripheral Lung CancerZHENG Tian-xiu, CHEN Qiu-yan, YU Bo, et al.(71)
- Correlation between the MSCT Imaging Features of Lung Adenocarcinoma and CEA, CA125, and CYFRA21-1*YU Min-lin, YANG Hai-xia, KONG Jie-jun, et al.(74)
- The Value of High-Resolution Chest CT in the Differential Diagnosis of Pneumonic-type Carcinoma of LungYANG Xiao-jing.(77)

Research on the Value of Examination Based on ^{18}F -FDG PET/CT Imaging in the Clinical Diagnosis and Treatment of Non-small Cell Lung Cancer*		YANG Xing, WANG Hong-zhou, HUANG Dong, et al.(80)
Application of Multi-slice Spiral CT Reconstruction in Early Detection of Lung Cancer		LU Zhi-qian, WANG Cheng-lin, LONG Fei-xiang, et al.(83)
CT Pulmonary Artery Predicts Right Heart Function and Early Mortality in Different Types of Acute Pulmonary Embolism		ZHANG Yan, WU Shan, HE Hao, et al.(86)
Analysis on Imaging Signs of Chest MSCT in 65 Cases with Pediatric Mycoplasma Pneumonia*		CHEN Chao.(89)
Correlation between CT Characteristics and Clinicopathology of Subcm Grinding Glass Nodules		CHEN Yue, DU Kun, SHEN Lei.(92)
Retrospective Analysis of Clinical Characteristics and HRCT Manifestations of 124 Patients with Connective Tissue Disease-Related Interstitial Lung Disease		HE Jie, ZHANG Xiu-ping, ZHOU Wei, et al.(96)
Study on the Correlation between CT Semi-Quantitative Score and Oxygenation Index of Severe COVID-19*		LIN Chun-ming, HUANG Hua, YANG Gen-dong, et al.(101)
CT Valuein Diagnosis and Clinical Classification of New Coronavirus Pneumonia		LIU Xiang-long, LI Yan, FANG Ling-yu, et al.(105)
High-Resolution CT Features of Patients with Pneumoconiosis Complicated with Pulmonary Tuberculosis in Imaging Department and Their Value in Differential Diagnosis		YANG Jie, JI Rui-ye, ZHANG Yu-xiang.(108)
Clinical Characteristics of Pulmonary Cryptococcal Infection in HIV-Negative Patients with Different CT Findings*		LIAO Qing-hua, DONG Yun-xu, HUANG Shan-shan, et al.(110)
Analysis on Clinical Diagnostic Value of CT Coronary Artery Calcification Score Combined with DCG Examination in Coronary Heart Disease*		ZHANG Gang, ZHANG Chuan-hai.(113)
Application of ECHO, DCG, and MSCT Coronary Artery Imaging in the Clinical Diagnosis of Silent Myocardial Ischemia		WEI Fang.(116)
Diagnostic Value of Dynamic Electrocardiogram, Ultrasound and, CTA in Coronary Artery Lesions of Different Severity		MA Hong-li, REN Yu-ju, XU Lei, et al.(119)
The Clinical Value of 3.0T MRI Dynamic Enhanced Scan Combined with MB-DWI in the Diagnosis of Breast Cancer		WANG Zhi-bao, ZHOU Zhi-qiang, WANG-Zhe, et al.(123)
Diffusion-Weighted Imaging Based on Mono-Exponential and Bi-Exponential Models : A Comparative Study in Differential Diagnosis of Benign and Malignant Breast Lesions*		TIAN Ye, CHEN Hai-dong, LIU Yu-tao, et al.(126)
Differential Diagnosis of Atypical Fibroadenoma from Invasive Breast Cancer with Multi-parameter MR Radiomics Tags*		DU Xiao-meng, CHEN Ai-qi, CAO Sheng-nan,et al.(130)

ABDOMEN IMAGING

MRI Diagnosis and Differential Diagnosis of Hepatic Focal Hyperplasia and Inflammatory Adenoma*		LU Zhi-chao, CHEN Shui-bin, LAI Jian-zhong.(134)
Imaging Characteristics of Liver Metastases of Colorectal Cancer in MSCT Enhanced Scanning*		GAO Lian-rong.(137)
Comparison on Efficiency between EUS and MRCP Imaging in the Differential Diagnosis of Benign and Malignant IPMN		WANG Chun-zheng, XU Lai-yan, HOU Li-li.(139)
Evaluated Value of MRI Multiple B-value DWI Imaging in the Staging of Patients with Chronic Kidney Disease		GUO Yong-bang, ZHANG Xiao-ya, GUO Qing-bang, et al.(142)
Evaluated Value of CT Perfusion Imaging on Clinical Staging and Lymph Node Metastasis of Cervical Cancer		LI Jin-luan.(145)
Imaging Features and Its Diagnostic Value of Fetal Agenesis of the Corpus Callosum in Transabdominal Ultrasound and Magnetic Resonance Imaging*		LYU Hong-bing, LIANG Na, LI Jing,et al.(148)
Application Value of Surgery of CT-guided or Ultrasound-Guided Celiac Plexus Neurolysis		TANG Bei, ZHANG Ling, ZHANG Qian, et al.(151)
Multislice Spiral CT (MSCT) Images and the Differential Diagnosis for Primary Duodenal Adenocarcinoma in 23 Cases*		LI Dan.(154)
Relationship between Signs of CT Texture Analysis of Colorectal Adenocarcinoma and Histopathology*		ZHANG Er-ning, ZHU Ji-xiang, BAO Zhi-guo, et al.(157)
Clinical Value of CT Signs in Distinguishing Benign and Malignant Intestinal Tract Diseases		GAO Yan-zhong, WANG Jing-jian, ZHANG Jun-jian, et al.(160)
Value of MSCT Reconstruction Technique and Three-Dimensional Rectal Ultrasound in Clinical Diagnosis and Treatment of Anal Fistula		WU Hong, YAN Xiao-chun, YI Kun.(163)

MUSCULOSKELETAL IMAGING

Invasion Signs of DR and CT of Benign Bone Lesions and the Differential Diagnosis Value*		ZHOU Hao-liang, SHEN Yuan-wang, YANG Hui, et al.(166)
Imultislice Spiral CT (MSCT) Maging Signs and Diagnostic Value of in Children with Osteosarcoma of Long Bone*		WAN Jun.(169)
Value of Multi-Slice Spiral CT ThreeDimensional Reconstruction in the Diagnosis of Classification of Intertrochanteric Fractures and in the Guidance of Surgical Scheme*		XIE Feng, ZHANG Ming-yong.(172)
Diagnostic Efficacy of Pseudo-CT Images based on MRI for Structural Lesions of Sacroiliitis		DONG Wan-ting, PAN Xiao-wen, LUO Rong-zhi, et al.(175)
Quantitative CT Study of Different Thoracic and Lumbar Vertebral Bone Mineral Density in Middle-Aged and Elderly Population*		JIANG Xin-xin, QIAN Wei-jun, LI Li.(179)
Comparison on Diagnostic Value between Multi-slice Spiral CT and Magnetic Resonance Imaging for MPNST*		CHEN Jun, LIAN Peng, JIANG Shi-jie, et al.(183)

CASE REPORTS

A Case of Nasal Pleomorphic Adenoma		LOU Qin, LI Bang-guo, XU Chun-yan, et al.(186)
A Case of Internal Carotid Artery Pseudoaneurysm after Skull Base Surgery		ZHANG Ming-xing, XIE Ming-guo.(187)

*" reflects the fund article

Since October 2020, the editorial office officially launched the online procurement and editing system. The authors' online investment steps are as follow: (1) to visit www.diagnochina.com and click. (2) Fill in the registration information and obtain the user name and password. (3) Login and check the submission instructions, template and copyright, and submit your paper according to the guidelines.