

ISSN 1004-406X  
CN 11-3027/R

# 中国脊柱脊髓杂志

2013年2月 第23卷 第2期 (总第191期)

CHINESE  
JOURNAL of  
SPINE and  
SPINAL CORD

Volume 23 Number 2

中国科学引文数据库 (CSCD) 来源期刊  
中国科技核心期刊

全国邮局订阅  
邮发代号: 82-457

ISSN 1004-406-X

02 >



9 771004 406006

万方数据



中华人民共和国卫生部  
中国康复医学会

# 中国脊柱脊髓杂志

Zhongguo Jizhu Jisui Zazhi

月刊 1991 年 10 月创刊 第 23 卷 第 2 期 2013 年 2 月 10 日出版 (总第 191 期)



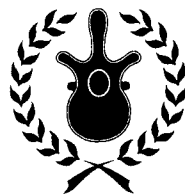

## 主管

中华人民共和国卫生部

## 主办

中国康复医学会  
中日友好医院

## 编辑

《中国脊柱脊髓杂志》编委会  
100029 北京市朝阳区樱花园东街  
中日友好医院内  
电话:(010)64284923,84205233  
传真:(010)64284923  
E-mail:cspine@263.net.cn  
http://www.cspine.org.cn

## 主编

张光铂 侯树勋

## 编辑部主任

李中实

## 出版

《中国脊柱脊髓杂志》杂志社

## 印刷

北京画中画印刷有限公司

## 发行

国内:北京市报刊发行局  
国外:中国国际图书贸易总公司  
100044 北京车公庄西路 35 号  
杂志国外代号 BM6688

## 订购

全国各地邮局 邮发代号 82-457

## 邮购

《中国脊柱脊髓杂志》发行部  
100029 北京市朝阳区樱花园东街  
中日友好医院内  
电话/传真:(010)84205510

## 广告经营许可证

京朝工商广字 0148 号

## 国内定价

每期 16 元,全年 192 元

## 刊号

ISSN 1004-406X  
CN 11-3027/R

本期责任编辑 彭向峰

## 目次

### 专家论坛

#### 退变性脊柱侧凸远端融合椎的选择

- 李 明(97)  
-----朱泽章(98)  
-----李 超(99)  
-----李 利,史亚民(100)

### 临床论著

#### 特发性胸椎侧凸选择性融合术后远端叠加现象

- 孙 旭,邱 勇,孙 超,等(103)

#### 脊柱侧凸胸椎椎弓根形态学分型系统的可信度

- 与可重复性研究-----姜亦坤,刘 一,付长峰(109)

#### 青少年特发性胸椎侧凸顶椎区椎弓根及椎管的形态学特征

- 周 松,朱泽章,邱 勇,等(113)

#### 特发性脊柱侧凸后路矫形术后两种引流方式的对比观察

- 王 亮,宋跃明,曾建成,等(119)

#### I 型神经纤维瘤病伴脊柱侧凸患者肋骨头脱入椎管的影像学特征

- 朱承跃,王守丰,邱 勇,等(124)

#### 后路截骨矫形手术治疗老年骨质疏松性陈旧胸腰椎骨折伴后凸畸形

- 徐冠华,崔志明,李卫东,等(129)

#### 经前路部分切除胸骨上端入路手术治疗上胸椎病变

- 谢 恩,郝定均,吴 起,等(135)

|                              |                    |
|------------------------------|--------------------|
| 青少年腰椎间盘突出症患者脊柱-骨盆矢状面形态的影像学研究 | 江 龙,朱泽章,邱 勇,等(140) |
| 轻中度颈脊髓压迫患者产生脊髓损害症状与体征的危险因素   | 张静涛,申 勇,张英泽,等(145) |

基础研究

|                                          |                    |
|------------------------------------------|--------------------|
| 幼猪脊柱侧凸模型中椎体与椎间盘楔形变的进展规律及其意义              | 钱邦平,郑 欣,邱 勇,等(151) |
| 褪黑素信号通路对青少年特发性脊柱侧凸软骨细胞增殖的影响              | 朱 锋,邱 勇,张 兴,等(156) |
| 汉族人群白介素 17 受体 C 基因单核苷酸多态性与青少年特发性脊柱侧凸的相关性 | 周 松,朱泽章,邱 勇,等(161) |
| 经骶 1-2 侧块螺钉固定的最大拔出力测定                    | 尤传飞,袁 峰,葛保健,等(166) |

综述

|                            |                  |
|----------------------------|------------------|
| 退变性脊柱侧凸手术治疗远端融合椎选择的研究进展    | 薛旭红,沈建雄,刘家明(170) |
| 青少年特发性脊柱侧凸患者低骨量原因的研究进展     | 程云忠,海 涌(174)     |
| 强直性脊柱炎颈胸段后凸畸形截骨矫形手术进展      | 冯 帆,钱邦平,邱 勇(178) |
| 远程缺血预处理对脊髓缺血再灌注损伤保护作用的研究进展 | 曾金芳,罗振中(181)     |

短篇论著

|                             |                    |
|-----------------------------|--------------------|
| Klippel-Feil 综合征颈椎后凸畸形的手术治疗 | 曹广如,廖文波,王 霞,等(185) |
| 无 X 线异常的颈脊髓损伤治疗结果观察         | 刘意强,韦国平,王成日,等(187) |

病例讨论

|                    |                    |
|--------------------|--------------------|
| 退变性脊柱侧凸的诊治原则及面临的问题 | 伍 骥,虞攀峰,黄蓉蓉,等(189) |
|--------------------|--------------------|

|                           |       |
|---------------------------|-------|
| 2012 年度《中国脊柱脊髓杂志》优秀编委及审稿人 | (192) |
|---------------------------|-------|

# Chinese Journal of Spine and Spinal Cord

Monthly Established in October, 1991 Volume 23, Number 2 February 10, 2013

## Responsible Institution

Ministry of Health, P.R.C

## Sponsor

Chinese Association of Rehabilitation  
Medicine  
China-Japan Friendship Hospital

## Editing

Editorial Board of Chinese Journal of  
Spine and Spinal Cord  
Address: China-Japan Friendship Hos-  
pital, Yinghuayuan East Street, Beijing,  
China, 100029  
Tel: (010)64284923, 84205233  
Fax (010)64284923  
E-mail: cspine@263.net.cn  
http: //www.cspine.org.cn

## Editor-in-chief

ZHANG Guangbo  
HOU Shuxun

## Managing Director

LI Zhongshi

## Publishing

Chinese Journal of Spine and Spinal  
Cord Publisher

## Printing

Beijing Picture in Picture Printing  
Co.ltd

## Overseas Distributor

China International Book Trading Cor-  
poration(P.O Box 399, Beijing, China)  
Code No. BM6688

## Mail Order

Editorial Department of Chinese Journal  
of Spine and Spinal Cord  
Address: China-Japan Friendship Hos-  
pital, Yinghuayuan East Street, Beijing,  
China, 100029

## CSSN

ISSN 1004-406X  
CN 11-3027/R

## CONTENTS IN BRIEF

### Editorial

|                                                                   |                       |
|-------------------------------------------------------------------|-----------------------|
| The selection of instrumented vertebrae in degenerative scoliosis |                       |
| -----                                                             | LI Ming(97)           |
| -----                                                             | ZHU Zezhang(98)       |
| -----                                                             | LI Chao(99)           |
| -----                                                             | LI Li, SHI Yamin(100) |

### Original articles

|                                                                                                                                              |       |
|----------------------------------------------------------------------------------------------------------------------------------------------|-------|
| Distal adding-on phenomenon after selective fusion for idiopathic thoracic scoliosis-----                                                    | (103) |
| SUN Xu, QIU Yong, SUN Chao, et al                                                                                                            |       |
| Reliability and reproducibility of morphologic classification for thoracic pedicles in scoliosis-----                                        | (109) |
| JIANG Yikun, LIU Yi, FU Changfeng                                                                                                            |       |
| The morphological abnormalities of pedicles and spinal canal in the apical region of adolescent idiopathic thoracic scoliosis-----           | (113) |
| ZHOU Song, ZHU Zezhang, QIU Yong, et al                                                                                                      |       |
| Clinical comparative analysis of two different post-surgery drainages in idiopathic scoliosis patients-----                                  | (119) |
| WANG Liang, SONG Yueming, ZENG Jiancheng, et al                                                                                              |       |
| The radiological features of rib head protrusion into the spinal canal in patients with scoliosis secondary to neurofibromatosis type 1----- | (124) |
| ZHU Chengyue, WANG Shoufeng, QIU Yong, et al                                                                                                 |       |
| Posterior osteotomy way for thoracolumbar kyphosis due to delayed osteoporotic vertebral fracture in elderly-----                            | (129) |
| XU Guanhua, CUI Zhiming, LI Weidong, et al                                                                                                   |       |
| Anterior approach and hemisection of stern for upper thoracic disease-----                                                                   | (135) |
| XIE En, HAO Dingjun, WU Qi, et al                                                                                                            |       |

Sagittal spino-pelvic alignment in adolescent patients with lumbar disc herniation  
----- (140)  
*JIANG Long, ZHU Zezhang, QIU Yong, et al*

The risk factors inducing spinal cord injury in cervical myelopathy patients with mild to moderate  
cervical cord compression----- (145)  
*ZHANG Jingtao, SHEN Yong, ZHANG Yingze, et al*

### Basic research

Progression of vertebral and disc wedging in immature porcine scoliosis model and its significance  
----- (151)  
*QIAN Bangping, ZHENG Xin, QIU Yong, et al*

The effect of melatonin on the proliferation of chondrocytes in the growth plate of the adolescent  
idiopathic scoliosis patients----- (156)  
*ZHU Feng, QIU Yong, ZHANG Xing, et al*

Interleukin-17 receptor C gene polymorphism associated with the susceptibility of adolescent  
idiopathic scoliosis in a Chinese Han population----- (161)  
*ZHOU Song, ZHU Zezhang, QIU Yong, et al*

The maximum pull-out force of the sacral 1-2 translateral mass screw, an in vitro experiment  
----- (166)  
*YOU Chuanfei, YUAN Feng, GE Baojian, et al*

### Review articles

Advancement of the selection for the distal fusion vertebra during surgical management of degenerative scoliosis  
----- (170)  
*XUE Xuhong, SHEN Jianxiong, LIU Jiaming*

Advancement of pathogenesis of low bone mass in adolescent idiopathic scoliosis----- (174)  
*CHENG Yunzhong, HAI Yong*

Progress of surgical management for cervicothoracic kyphosis due to ankylosing spondylitis----- (178)  
*FENG Fan, QIAN Bangping, QIU Yong*

The protection of remote ischemic preconditioning after spinal cord ischemic reperfusion injury----- (181)  
*ZENG Jinfang, LUO Zhenzhong*

### Short communication

The surgical treatment of cervical kyphosis with Klippel-Feil syndrome----- (185)  
*CAO Guangru, LIAO Wenbo, WANG Xia, et al*

Treatment for cervical spinal cord injury without radiographic abnormality----- (187)  
*LIU Yiqiang, WEI Guoping, WANG Chengri, et al*

### Case discussion

Principle of the diagnosis and treatment in degenerative scoliosis and its problems----- (189)  
*WU Ji, YU Panfeng, HUANG Rongrong, et al*